POONEBOINA YADAMMA 01/04/2021 12:18:47

65 Years Female SRINIVASA HEART CENTRE,HNK,WGL.

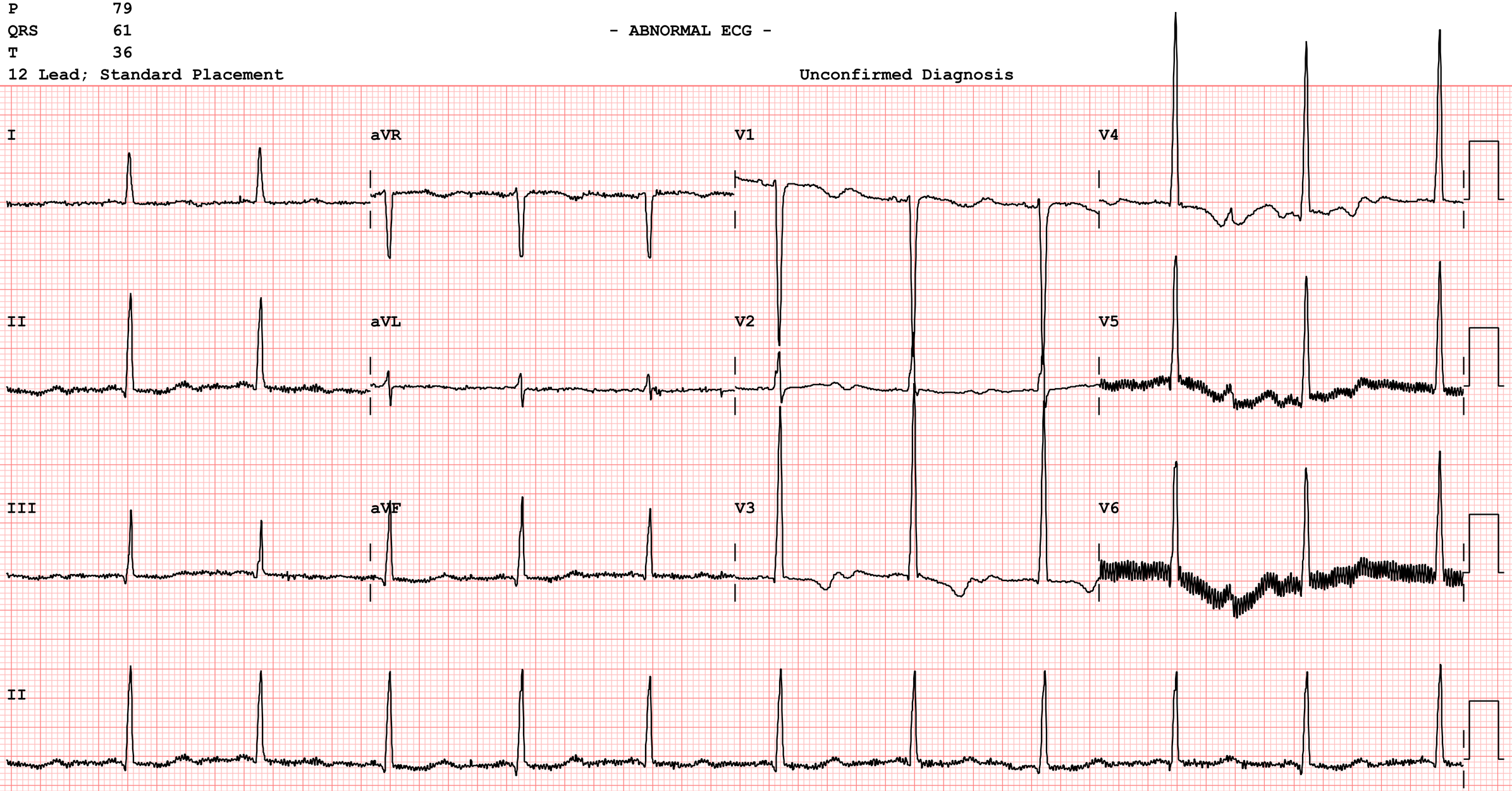
Rate	67	. SINUS RHYTHM	normal P axis, V-rate 50- 99
RR	896	. PROBABLE LEFT ATRIAL ENLARGEMENT	P >50mS, <-0.10mV V1
PR	129	. ABNORMAL R-WAVE PROGRESSION, EARLY TRANSITION	QRS area>0 in V2
QRSD	86	. PROBABLE LVH WITH SECONDARY REPOL ABNRM	multiple LVH criteria
QT	477	. ST ELEVATION, CONSIDER INFERIOR INJURY	ST >0.08mV, II III aVF
QTcB	504	. PROLONGED QT INTERVAL	QTc >500mS
QTcF	495	. ARTIFACT IN LEAD(S) I,II,III,aVR,aVL,aVF,V5,V6 AND BASELINE WANDER IN LEAD(S) V5	

--AXIS--

P	79
QRS	61
T	36

- ABNORMAL ECG -

12 Lead; Standard Placement Unconfirmed Diagnosis



Device: Speed: 25 mm/sec Limb: 10 mm/mV Chest: 10.0 mm/mV F 60~ 0.15-150 Hz 100B CL P?